

Solid Pseudopapillary Tumor of Pancreas

Ayşe Betül ÖZTÜRK*

Department of pediatric surgery, Aksaray University, Turkey.

***Corresponding Author:** Ayşe Betül ÖZTÜRK, Department of pediatric surgery, Aksaray University, Turkey.

Received: March 28, 2019; **Published:** April 13, 2019

Solid pseudopapillary tumor of pancreas (SPPT) is a rare neoplasm of pancreas. Almost %2 of all primary pancreatic neoplasms [1]. It was first described by Frantz in 1959. Female/male ratio is about 9,5 [1]. Although SPPT is usually a benign clinical condition, there is a malignant potential [2]. These tumors might originate from ductal and acinar pancreatic cells, endocrine cells and pluripotent stem cells [3].

A 13 years old girl presented with abdominal pain. In physical examination the mass is palpable between epigastrium and right upper quadrant. Laboratory findings were normal. Tumor markers were normal. Abdominal USG and CT showed the solid mass (figure 1).

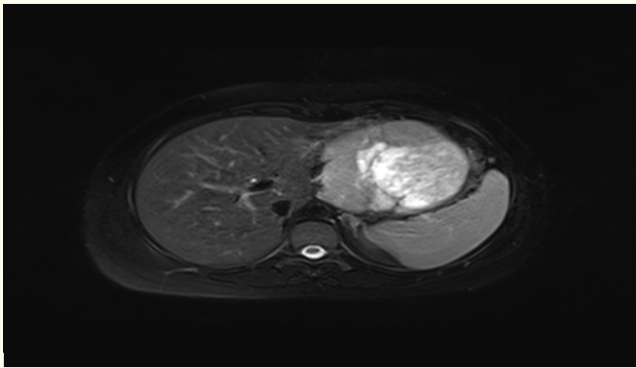

Figure 1: Abdominal CT.

The mass was resected completely at the surgery. The pathologic diagnosis was solid pseudopapillary tumor of pancreas. The patient discharged with full recovery at the second postoperative day. At the 1 year control, there were no signs of the tumor.



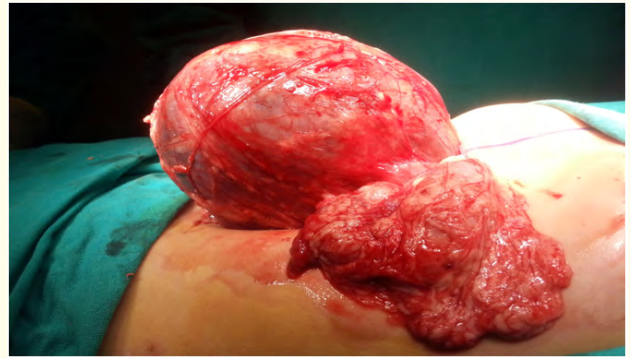

Figure 2: Total resection.

In conclusion, SPPT is a rare clinical condition. It is usually a benign lesion and diagnosed incidentally. The most frequent complaint is abdominal pain. Abdominal USG and CT has to be observed before the operation. Total resection of the tumor is necessary, but sometimes the treatment has to continue with chemotherapy.

Bibliography

1. Morohoshi T, *et al.* "Exocrine pancreatic tumors and their histological classification: a study based on 167 autopsy and 97 surgical cases". *Histopathology* 7 (1983): 645-661.
2. Rebhandl W, *et al.* "Solid-pseudopapillary tumor of the pancreas (Frantz tumor) in children: report of four cases and review of the literature". *Journal of Surgical Oncology* 76 (2001): 289-296.
3. Pezzi CM, *et al.* "Papillary-cystic neoplasm of the pancreas". *Journal of Surgical Oncology* 37 (1988): 278-285.

Volume 2 Issue 5 May 2019

© All rights are reserved by Ayşe Betül ÖZTÜRK.