ACTA SCIENTIFIC DENTAL SCIENCES (ISSN: 2581-4893)

Volume 5 Issue 4 April 2021

Research Article

Pattern of Mandibular Third Molar Impaction in North-Central Nigeria: Panoramic Radiographic Assessment

Seidu Adebayo Bello^{1,2} and Nathan Ukuoghene Ikimi^{1,2*}

¹Dental and Oral Maxillofacial Surgery Department, State House Medical Centre, State House, Aso Rock, Abuja FCT, Nigeria ²QH Specialist Dental Clinics and Research Centre/International Craniofacial Academy, Gwarinpa, Abuja FCT, Nigeria

*Corresponding Author: Nathan Ukuoghene Ikimi, Dental and Oral Maxillofacial Department, State House Medical Centre, Aso Rock, Abuja FCT, Nigeria. Received: March 02, 2021 Published: March 22, 2021 © All rights are reserved by Seidu Adebayo Bello and Nathan Ukuoghene Ikimi.

Abstract

The third molar is the most common tooth in the mouth that fails to erupt partially or completely into its functional position and this could be because of an impediment on the eruption path. Management of impacted third molar is usually by a surgical procedure extraction and successful treatment is enhanced with the aid of a radiograph which is either the periapical x-ray or the panoramic radiograph. This study reports on a large population of patients, using the panoramic radiograph to evaluate and compare with the periapical radiograph the various pattern of the impacted mandibular third molar presented in north central Nigeria.

A retrospective examination of digital panoramic radiographs obtained from patients who had surgical extractions of impacted mandibular molars between March 2016 to April 2020. The data obtained were analysed using the Statistical Packages for the Social Sciences (SPSS) version 20. Chi-square test was done to determine statistical significance which was set as P < 0.05.

There were 366 (55.8%) male and 289 (44.1%) females, with an age range of 16 to 70years and a mean age of 34 ± 12.5 years. Impaction was found on one side of the mandible in 30.3% and on both sides of the mandible in 69.5% of the patients and the most common type of impaction according to Winter's classification was mesioangular impaction and found more common among males in this study at 43.4%.

Our results here gave better clarity with the use of the panoramic radiographs and therefore strongly recommends the orthopantomogram (OPG) before any mandibular 3rd molar extraction is done.

Keywords: Impacted Third Molar; Orthopantomogram; Panoramic; Periapical; Pattern

Abbreviations

OPG: Orthopanthomogram; 2nd: Second; 3rd: Third; CEJ: Cementoenamel Junction; SPSS: Statistical Packages for the Social Sciences

Introduction

An impacted tooth is one that fails to erupt partially or completely into its functional position in the dental arch [1,2]. This is usually a pathological failure and might be because of an impediment on the eruption path created by soft tissue, dental hard tissue, or bone, resulting in some oral health challenges such as pericoronitis, cysts formation, root resorption of adjacent tooth or even neoplasm [3-5]. Eshghpour, *et al.* reported on the uniqueness of the third molar as being the most common tooth to be impacted [6]

Citation: Seidu Adebayo Bello and Nathan Ukuoghene Ikimi. "Pattern of Mandibular Third Molar Impaction in North-Central Nigeria: Panoramic Radiographic Assessment". *Acta Scientific Dental Sciences* 5.4 (2021): 184-191.

and this impaction could compromise the strength of the angle of the mandible resulting in a fracture of the mandible as a complication [5]. Symptomatic treatment of impacted third molar (3rd) by a surgical extraction and careful wound closure procedure is usually done by a dental surgeon who has received some training in impacted mandibular third molar (3rd molar) surgical extraction so that post-extraction complications are reduced or avoided [7].

The impacted mandibular 3rd molar has various classifications, one of which is the Winter's classification [8], while another is Pell and Gregory's [9] classification. A good understanding of the classifications of impacted mandibular 3rd molar is particularly important since they can help the clinician to make treatment modification for anticipated challenges [10] which could affect post-operative morbidity of the surgery [11]. Winter's classification of the impacted mandibular 3rd molar is based on the level of impaction in relationship to an imaginary line drawn from the occlusal plane of the first and second (2nd) molar to the retromolar region of the mandible as shown in a dental radiograph [8]. Thus, the impaction is classified as mesioangular, distoangular, buccolingual, ectopic, vertical, and horizontal. Furthermore, Pell and Gregory [9] classified the impacted mandibular 3rd molar based on the level of the cementoenamel junction (CEJ) of the 2nd molar. When the impacted 3rd molar is above the CEJ of the 2rd molar it is describes as Level A; when the impacted 3rd molar is below the CEJ of the 2rd molar and is partially buried in the alveolar bone, it is known as Level B; when the impacted 3rd molar is completely buried in the bone, it is known as Level C. Additionally, the relationship of the impacted 3rd molar to the anterior border of the ramus of mandibular with the available space, distal to the 2nd molar was also used by Pell and Gregory to classify the impacted mandibular 3rd molar. When the space is sufficient for the 3rd molar to erupt, it is known as Class 1; when the 3rd molar has a little space to partially erupt, it is known as Class 2 and when there is no available space for the eruption of the 3rd molar, it is called Class 3.

Studies in different regions of the world has described various patterns of mandibular 3rd molar impactions with the aid of either the periapical radiograph or the orthopantomograpm (OPG). In the Northeast region of Iran, a study using the OPG reported that mesioangular impaction of mandibular 3rd molar was significantly higher at 48.67% than other types of mandibular 3rd molar impaction [5]. Another study in Southeast region of Iran using the OPG

reported a prevalence of 44.3% for mesioangular mandibular 3rd molar impaction as being the highest type of impaction [12]. Hassan's report from the Western region of Saudi Arabia, also using the OPG ranked mesioangular as the most common types of mandibular 3rd molar impaction at prevalence of 33.5% [13]. Passi., et al. using a combination of OPG and periapical radiograph among Delhi-National Capital Region population described the mesioangular impactions at 49.2% as the most common type of 3rd molar impaction with more males (60.8%) having 3rd molar impaction than females (39.2%) [14]. Furthermore, report on a Singapore Chinese population, using the OPG stated that the mesioangular pattern of 3rd molar impaction was the most common type of impaction occurring however, more females (56%) than males (44%) had 3rd molar impaction [15]. On the other hand, a male to female ratio of 1.2:1, in 3rd molar impactions was reported in Dar es Salaam, Tanzania while using the OPG with mesioangular 3rd molar impaction reported as the most common type of impaction at 738 (76%) [16].

Similar studies in Nigeria, has described the patterns of various types of 3rd impaction using the periapical radiographs. Osunde and Bassey reported from South-south Nigeria a prevalence of 44.9% for mesioangular, 21.2% for distoangular, 28.2% for horizontal and 5.1% for vertical types of 3rd molar impactions [1]. Gbotolorun., *et al.* reported a prevalence of 53.4% for mesioangular impaction of the 3rd molar in South-west Nigeria [14,17]. Adelusi and Okoje also reported a high prevalence for mesioangular impaction in South-west Nigieria [15,18] and a similar result of high prevalence was reported from the North-western region of Nigeria [16,19].

The orthopantomogram (OPG) which is a panoramic single radiograph of the mandible and the maxilla is the standard diagnostic tool recommended to evaluate the impacted 3rd molar especially with its ability to reveal the position of the inferior alveolar canal in relationship with the roots of the impacted 3rd molar and this information is important preoperatively to reduce the risk of nerve injury [17,20]. If the radiological markers on the panoramic radiograph shows that the roots of the impacted 3rd molar and mandibular channel are in proximity, then it is recommended that additional investigation should be done using the Cone beam computer tomography (CBCT) where cross-sectional and multiplanar reconstruction is obtained to determine the relationship of vascular-nerve bundle and the root [21-24]. However, with the modern development of the use of the OPG in the management of the im-

Citation: Seidu Adebayo Bello and Nathan Ukuoghene Ikimi. "Pattern of Mandibular Third Molar Impaction in North-Central Nigeria: Panoramic Radiographic Assessment". Acta Scientific Dental Sciences 5.4 (2021): 184-191.

pacted mandibular 3rd molar, there has not been any report to the best of our knowledge from the North-central region of Nigeria that used the OPG to describe the pattern of 3rd molar impaction.

Aim of the Study

The focus of this study is therefore to report on a large population of patients using the OPG to get panoramic radiographs for better evaluation and appreciation of the various pattern presented by the impacted 3rd molar.

Materials and Methodology

This is retrospective examination of digital panoramic radiographs obtained from patients who had surgical extractions of impacted mandibular molars at the State House Clinic Asokoro Abuja and QH Specialist Dental Clinics and Research Centre at Gwaripa, Abuja between March 2016 to April 2020. Panoramic radiographs of patients below the age of 15 years, radiographs indicating missing second molars and those with artifacts were all excluded from this examination. The radiographs were obtained at both centres with the ORTHOPHOS XGPlusDS/Ceph (Sirona Dental systems GmbH, Bensheim, Germany) digital panoramic machine (tube voltage: 60 - 90 kV, tube current: 3 - 16 mA, total filtration of X-ray tube assembly: > 2.5 mm and magnification coefficient: 1.25). Obtained from their medical records were information such as age, gender, residence, presence of caries in the second molar, past dental history, and indication for extraction. Winter's Classification [8] with Pell and Gregory's classifications [9] were both used by a trained, calibrated examiner who is an oral maxillofacial surgeon to interpret all digital panoramic radiographs and immediately record the interpretations in an already designed excel spread sheet for this research. The data obtained were analysed using the Statistical Packages for the Social Sciences (SPSS) version 20 (SPSS-Inc., Chicago, US). Frequencies and percentages were used for categorical variables while mean and standard deviation for the continuous variable. Chi-square test was done to determine statistical significance which was set as P < 0.05.

Figure 1 Illustrations of 3rd molar impaction according to Winter's classification; Pell and Gregory's classification.

Evaluation using Pell and Gregory classification would be done in this study according to the position of the impacted mandibular 3rdmolar in relationship with the CEJ of the 2nd molar.

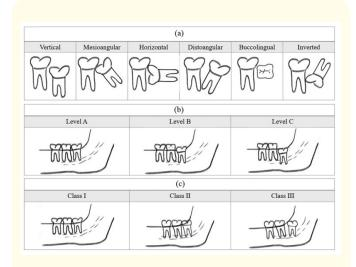

Figure 1: (a) Winter's classification for impacted 3rd mandibular molar showing the various types of angulation seen on OPG. (b) Pell and Gregory's Classification of the impacted 3rd mandibular molar depth in relation to the cementoenamel junction (CEJ) of the second molar. (c) Pell and Gregory's Classification of impacted 3rd mandibular molars displaying the molar relationship with the anterior border of the Ramus.

Images: Courtesy of Alfadil I and Almajed E [25].

Position A) When occlusal level of impacted mandibular 3^{rd} molar is above the CEJ of 2^{nd} molar.

Position B) When the impacted mandibular 3^{rd} molar is between the alveolar bone and the CEJ of the 2^{nd} molar.

Position C) When impacted mandibular 3^{rd} molar is below the CEJ of the 2^{nd} molar.

Results

A total number of 655 panoramic radiographs were viewed from patients that presented at two dental clinics, the State House Clinic and QH Specialist Dental Clinics and Research Centre at Gwarinpa, Abuja. There were 97 (14.8%) patients from the former clinic while 558 (85.2%) were from the later. There were 366 (55.8%) males and 289 (44.1%) females, with an age range of 16 to 70years and a mean age of 34 ± 12.5 years. The panoramic ra-

Citation: Seidu Adebayo Bello and Nathan Ukuoghene Ikimi. "Pattern of Mandibular Third Molar Impaction in North-Central Nigeria: Panoramic Radiographic Assessment". *Acta Scientific Dental Sciences* 5.4 (2021): 184-191.

diographs were viewed from 477 patients, 30.3% patients with unilateral impaction and 69.5% patients with bilateral impaction.

	Frequency	Percent
Male	366	55.9
Female	289	44.1
Total	655	100.0

Table 1: Sex Distribution among the Participants in the Study

Discussion

In this study, among the 655 radiographs viewed, females with 3rd molar impaction accounted for 44.1% while male accounted for

	Frequency	Percent
Single Impaction	199	30.4
Double Impaction	456	69.6
	655	100.0

Table 2: Single and double mandibular 3rd molar impaction. ^β: Bilateral impaction (double) was more at 69.5%.

Vertical		Winter's Classification					Tatal	
Mesioangular		Distoangular	Horizontal	Buccolingual			Total	
		Count	107	159	52	39	9	366
	Male	%						
Sex	within	29.2%	43.4%	14.2%	10.7%	2.5%	100.0%	
		Sex						
Jex		Count	108	118	39	18	6	289
	Female	%						
		within	37.4%	40.8%	13.5%	6.2%	21%	100.0%
		Sex						
Total Co		Count	215	277	91	57	15	655
% within Sex 32.		32.8%	42.3%	13.9%	8.7%	2,3%	100.0%	

Table 3: Winter's classification.

For both sexes, mesioangular impaction was the most common type of 3rd molar impaction recorded and this was followed by vertical impaction. The male had more mesioagular impaction at 43.4% than the female. Buccolingual impaction was the least for both sexes.

55.8%, thus the recorded number of 3rd molar impaction as shown on radiographs were more in males than females. While no clear reason can be attributed for this increase in number of males, this report however agrees with the report of Stanley., *et al.* who recorded more 3rd molar impaction in males and ascribed it to his facility being more accessible to males [26]. Eighty-five per cent of the patients in this study are from a private facility where cost of treatment is high [26], hence the record of attendance of male were more since they are more likely to be employed compared to the females and were thus able to afford the cost of treatment. On the other hand, some authors have reported a female majority in the number of 3^{rd} molar impaction [27-29] and this has been credited partly to the female's lower tolerance of dental pain which makes them to seek early dental care more frequently than males [1,33]. In addition, it is believed that females usually stop growing when the 3^{rd} molar just begin to erupt while the mandible of the male continues to grow during the eruption of the 3^{rd} molar thereby creating more space for the 3^{rd} molar to properly erupt in the man-

Citation: Seidu Adebayo Bello and Nathan Ukuoghene Ikimi. "Pattern of Mandibular Third Molar Impaction in North-Central Nigeria: Panoramic Radiographic Assessment". *Acta Scientific Dental Sciences* 5.4 (2021): 184-191.

			Position 1	Position 2	Position 3	Total
Sex	Male	Count	101	218	47	366
		% within	27.6%	59.6%	12.8%	100.0%
		Sex				
	Female	Count	95	180	14	289
		% within	32.9%	62.3%	4.8%	100.0%
		Sex				
Total (Count	196	398	61	655
% within Sex 29		29.9%	60.8%	9.3%	100.0%	

Table 4: Pell and Gregory Ramus relation.Position 2 at 62.3% was the highest position based on Ramusrelation and it was found more in females while position 3 washigher in males than females. The total count had 60.8% inposition 2 as the highest in this study.

			Occlusal	Occlusal	Occlusal	Total
			Α	В	C	Total
Sex	Male	Count	261	74	31	366
		% within	71.3%	20.2%	8.5%	100.0%
		Sex				
	Female	Count	203	74	12	289
		% within	70.2%	25.6%	4.2%	100.0%
		Sex				
Total		Count	464	148	43	655
% within Sex		70.8%	22.6%	6.6%	100.0%	

Table 5: Pell and Gregory occlusal relation.Occlusal A and C were both higher in males at 71.3% and 8.5%respectively while occlusal B was higher in females at 25.6% thanin males. Occlusal A was recorded as the highest occlusalrelationship in this study at 70.8%.

dible of males [18]. Nevertheless, other authors have also reported no gender differences in lower 3rd molar impaction in some population [1,18,33]. Also recorded here with OPG was more bilateral 3rd molar impaction (69.5%) than unilateral impaction (30.3%). This result agrees with the result of Khan., *et al.* [10] who reported bilateral impactions in 70% of cases using both periapical radiographs and orthopantomograms. Possible explanation for having more bilateral impaction than unilateral explanation could be due to lack of space that originally caused the 3rd molar impaction, and this lack of space is not limited to one side of the mandible alone but occurs on both sides [10].

The mesioangular type of 3rd molar impaction was found to be the most common impaction in our study, although this was not statistically significant in relation to sex. Nevertheless, this finding is in consonance with previous studies that gave reports where periapical radiographs were examined [1,14,18] and OPG were used [5,12,15,16,18]. While Stanley., et al. [26] and Benediktsdottir., et al. [33] both reported that the vertical impactions were the most common type of mandibular 3rd molar impaction in their studies using periapical radiographs, our study on the other hand, using the OPG recorded the vertical impaction at 32.8% as the second most common type of 3rd impaction. Using the Pell and Gregory's Classification [9] Position 2 was found as the most common position (60.8%) however, this was not statistically significant in this study. Position 1 was recorded 29.9% while Position 3 was found in 9.3% of our OPG. This result agrees with similar findings in which the OPG were used by Khan., et al. [10], Hashemipour., et al. [12], Almendros-Marques., et al. [34] but disagrees with the report of Obiechina., et al. [35] who used periapical.

Occlusal level A was the most common depth of impaction in this study at 70.8%, and this also was no statistically significant in this study. This was followed by occlusal level B at 22.6% and occlusal level C at 6.6%. This result is however different from that of Eshghpour., et al. [5], Khan., et al. [10], Hassan [13], Quek., et al. [15], Almendros-Marqués., et al. [34] and Biu., et al. [36] who all used the OPG and reported Level B depth as the most common in their studies. Hashemipour., et al. [12] using the OPG agrees with Obiechina., et al. [35] who used periapical radiographs, both reported occlusal level C as the most common occlusal level in their studies. It has been argued that these different findings from various authors could have arisen because some researchers evaluate the 3rd molar impaction level from the CEJ of the 2nd molar in relation to the alveolar bone level excluding the erupted 3rd molar while others evaluated according to the relationship of the occlusal surfaces of the 3rd molar and the CEJ of adjacent 2nd molar [5]. In this study, evaluation was done according to the relationship of the occlusal level of the 3rd molar with the CEJ of the 2nd molar.

Citation: Seidu Adebayo Bello and Nathan Ukuoghene Ikimi. "Pattern of Mandibular Third Molar Impaction in North-Central Nigeria: Panoramic Radiographic Assessment". *Acta Scientific Dental Sciences* 5.4 (2021): 184-191.

Conclusion

This study has reported on the radiographs from the OPG of a large population describing the impaction pattern observed. A few differences were noticed in impaction patterns of other studies especially where the periapical radiographs were use, but majority of our observations were in consonance with studies from other parts of the world where OPG were also used. Our results being different when the OPG was used could have been from the clarity and broad view we got while viewing panoramic radiographs produced by the OPG. For better treatment predictability and outcome, requesting for an OPG before any impacted mandibular 3rd molar extraction is done, should be the golden standard.

Conflict of Interest

None to declare.

Acknowledgement

The efforts of Dr Adeoye John Ademola for making out time to review the statistics.

Bibliography

- 1. Osunde OD and Bassey GO. "Pattern of impacted mandibular third molars in Calabar, Nigeria". *African Journal of Medical and Health Sciences* 15 (2016): 14-17.
- Alling CC and Catone GA. "Management of impacted teeth". Journal of Oral and Maxillofacial Surgery 51.1-1 (1993): 3-6.
- Peterson LJ., *et al.* "Contemporary Oral and Maxillofacial Surgery". 2nd edition. Missouri: Mosby (1993): 225-260.
- 4. Ma'aita J and Alwrikat A. "Is the mandibular third molar a risk factor for mandibular angle fracture?" *Oral Surgery, Oral Medicine, Oral Pathology, and Oral Radiology* 89.2 (2000): 143-146.
- Eshghpour M., *et al.* "Pattern of mandibular third molar impaction: A cross-sectional study in northeast of Iran". *Nigerian Journal of Clinical Practice* 17.6 (2014): 673-677.
- Eshghpour M., *et al.* "Effect of menstrual cycle on frequency of alveolar osteitis in women undergoing surgical removal of mandibular third molar: a single-blind randomized clinical trial". *Journal of Oral and Maxillofacial Surgery* 71.9 (2013): 1484-1489.

- Bello SA., *et al.* "A randomized comparison of the effect of partial and total wound closure techniques on postoperative morbidity after mandibular third molar surgery". *Journal of Oral and Maxillofacial Surgery* 69.6 (2011): e24-30.
- Winter GB. "Principles of exodontias as applied to the impacted third molar 1st ed". St. Louis American medical books 1926. In Contemporary Oral and Maxillofacial Surgery. 2nd edition. Edited by: Peterson LJ., et al. (1993): 225-260.
- Pell GJ and Gregory BT. "Impacted mandibular third molars: classification and modified techniques for removal". *Dental Digest* 19 (1933): 430.
- 10. Khan MA., *et al.* "Frequency of Different Types of Mandibular Third Molar Impactions". *International Journal of Medical Research and Health Sciences* 8.6 (2019): 120-124.
- 11. Bello SA., *et al.* "Effect of age, impaction types and operative time on inflammatory tissue reactions following lower third molar surgery". *Head and Face Medicine* 7 (2011): 8.
- Hashemipour MA., *et al.* "Incidence of impacted mandibular and maxillary third molars: A radiographic study in a Southeast Iran population". *Medicina Oral, Patologia Oral, Cirugia Bucal* 18 (2013): e140-145.
- Hassan AH. "Pattern of third molar impaction in a Saudi population". *Clinical, Cosmetic and Investigational Dentistry* 2 (2010): 109-113.
- Passi D., *et al.* "Study of pattern and prevalence of mandibular impacted third molar among Delhi-National Capital Region population with newer proposed classification of mandibular impacted third molar: A retrospective study". *National Journal of Maxillofacial Surgery* 10.1 (2019): 59-67.
- Quek SL., *et al.* "Pattern of third molar impaction in a Singapore Chinese population: A retrospective radiographic survey". *The International Journal of Oral and Maxillofacial Surgery* 32 (2003): 548-552.
- Msagati F., *et al.* "Pattern of occurrence and treatment of impacted teeth at the Muhimbili National Hospital, Dar es Salaam, Tanzania". *BMC Oral Health* 13 (2013): 37.

Citation: Seidu Adebayo Bello and Nathan Ukuoghene Ikimi. "Pattern of Mandibular Third Molar Impaction in North-Central Nigeria: Panoramic Radiographic Assessment". *Acta Scientific Dental Sciences* 5.4 (2021): 184-191.

- Gbotolorun OM., et al. "Impacted mandibular third molars: presentation and postoperative complications at the Lagos University Teaching Hospital". Nigerian Quarterly Journal of Hospital Medicine 17.1 (2007): 26-29.
- Adelusi EA and Okoje VN. "Pattern of Mandibular Third Molar Presentation: Ten Years' Experience at the University College Hospital Ibadan". *Dentistry* 8 (2018): 516.
- Osunde OD., *et al.* "A comparative study of the effect of sutureless and multiple suture techniques on inflammatory following third molar surgery". *The International Journal of Oral and Maxillofacial Surgery* 41 (2012): 1275-1279.
- 20. Kanazirska PG., *et al.* "Comparison of diagnostic capabilities of Orthopantomography and Cone beam computed tomography in determining the topographic relationship between impacted mandibular third molars and mandibular channel". *Journal of IMAB* 23.2 (2017): 1546-1549.
- De Melo Albert DG., *et al.* "Comparison of orthopantomographs and conventional tomography images for assessing the relationship between impacted lower third molars and the mandibular canal". *Journal of Oral and Maxillofacial Surgery* 64.7 (2006): 1030-1037.
- Lübbers HT., *et al.* "Anatomy of impacted lower third molars evaluated by computerized tomography: is there an indication for 3-dimensional imaging?" *Oral Surgery, Oral Medicine, Oral Pathology, and Oral Radiology* 111.5 (2011): 547-550.
- 23. Nakayama K., *et al.* "Assessment of the relationship between impacted mandibular third molars and alveolar inferior nerve with dental 3-dimensional computed tomography". *Journal of Oral and Maxillofacial Surgery* 67.12 (2009): 2587-2259.
- Suomalainen A., *et al.* "Reliability of CBCT and other radiographic methods in preoperative evaluation of lower third molars". *Oral Surgery, Oral Medicine, Oral Pathology, and Oral Radiology* 109.2 (2010): 276-284.
- Alfadil I and Almajed E. "Prevalence of impacted third molars and the reason for extraction in Sausi Arabia". *The Saudi Dental Journal* 32.5 (2020): 262-268.

- 26. Stanley HR., *et al.* "Pathological sequelae of "neglected" impacted third molars". *Journal of Oral Pathology and Medicine* 17 (1988): 113-117.
- 27. Akinwande JA. "Mandibular third molar impaction-A comparison of two methods for predicting surgical difficulty". *Nigerian Dental Journal* 10 (1991): 3-7.
- Seward GR., *et al.* "An outline of Oral Surgery Part 1". 2ND edition. Bombay. Varghese Publishing House; (1988): 52-70.
- 29. Santamaria J and Arteagoitia I. "Radiologic variables of important clinical significant in the extraction of impacted mandibular third molars". *Oral Surgery, Oral Medicine, Oral Pathology, and Oral Radiology* 84 (1997): 469-473.
- Colorado-Bonnin M., *et al.* "Quality of life following lower third molar removal". *International Journal of Oral and Maxillofacial Surgery* 35 (2006): 343-347.
- Kim JC., *et al.* "Minor complications after mandibular third molar surgery: Type, incidence, and possible prevention". *Oral Surgery, Oral Medicine, Oral Pathology, and Oral Radiology* 102 (2006): e4-11.
- 32. Hattab FN., *et al.* "Impaction status of third molars in Jordanian students". *Oral Surgery, Oral Medicine, Oral Pathology, and Oral Radiology* 79 (1995): 24-29.
- Benediktsdóttir IE., *et al.* "Mandibular third molar removal: Risk indicators for extended operation time, postoperative pain, and complications". *Oral Surgery, Oral Medicine, Oral Pathology, and Oral Radiology* 79 (2004): 434-446.
- Almendros-Marqués N., et al. "Factors influencing the prophylactic removal of asymptomatic impacted lower third molars". *International Journal of Oral and Maxillofacial Surgery* 37 (2008): 29-35.
- 35. Obiechina AE., *et al.* "Third molar impaction: Evaluation of the symptoms and pattern of impaction of mandibular third molar teeth in Nigerians". *Odonto-Stomatologie Tropicale* 24 (2001): 22-25.

Citation: Seidu Adebayo Bello and Nathan Ukuoghene Ikimi. "Pattern of Mandibular Third Molar Impaction in North-Central Nigeria: Panoramic Radiographic Assessment". *Acta Scientific Dental Sciences* 5.4 (2021): 184-191.

36. Bui CH., *et al.* "Frequencies, and risk factors for complications after third molar extraction". *Journal of Oral and Maxillofacial Surgery* 61.12 (2003): 1379-1389.

Assets from publication with us

- Prompt Acknowledgement after receiving the article
- Thorough Double blinded peer review
- Rapid Publication
- Issue of Publication Certificate
- High visibility of your Published work

Website: www.actascientific.com/ Submit Article: www.actascientific.com/submission.php Email us: editor@actascientific.com Contact us: +91 9182824667

Citation: Seidu Adebayo Bello and Nathan Ukuoghene Ikimi. "Pattern of Mandibular Third Molar Impaction in North-Central Nigeria: Panoramic Radiographic Assessment". *Acta Scientific Dental Sciences* 5.4 (2021): 184-191.